

Research Article

Current Opinions in Neurological Science

ISSN: 2575-5447

Downbeating Nystagmus in Benign Paroxysmal Positional Vertigo: an Apogeotropic Variant of Posterior Semicircular Canal

Sergio Carmona^{1*}, Guillermo Zalazar¹, Romina Weisnchelbaum², Gabriela Grinstein², Hayo Breinbauer³ and Giacinto Asprella Libonati⁴

- 1 Department of Neuro-Otology, Fundación San Lucas para la Neurociencia, Rosario, Argentina
- ²Department of Neuro-otology. INEBA (Instituto de Neurociencias de Buenos Aires), Argentina
- ³Otolaryngology Department, Hospital San Juan de Dios, University of Chile, Santiago, Chile
- ⁴Head of the division of ENT and Head and Neck Surgery, Hospital "Giovanni Paolo II", Policoro, Italia

*Corresponding Author: Sergio Carmona, Department of Neuro-Otology, Fundación San Lucas para la Neurociencia, Sarmiento 1501, Rosario, Santa Fe, Argentina.

Received: December 09, 2017; Published: December 13, 2017

Abstract

BPPV is the most frequent peripheral vestibular syndrome. In most cases, the interpretation of paroxysmal positional nystagmus presents no difficulty. We present a series of cases of patients with BPPV of posterior semicircular canal apogeotropic variant, atypical manifestation for this type of disorder. We included 20 patients who presenting symptoms and vestibular signs consistent with BPPV of the anterior canal and that, subsequently, were diagnosed as having PSC BPPV.

Keywords: Down beating nystagmus; Apogeotropic variant; Benign paroxysmal positional vertigo; Episodic vestibular syndrome; BPPV

Abbreviations: ASC: Anterior semicircular canal; BPPV: Benign paroxysmal positional vertigo; DB: Downbeating nystagmus; DH: Dix-Hallpike maneouver; LPCS: Left posterior semicircular canal; MRI: Magnetic resonance imaging; PPN: Paroxysmal positional nystagmus; PSC: Posterior semicircular canal; RPCS: Right posterior semicircular canal

Volume 1 Issue 6 December 2017

© All Copy Rights are Reserved by Sergio Carmona., et al.

Introduction

Benign paroxysmal positional vertigo (BPPV) is the most frequent within peripheral vestibular syndromes [1]. The interpretation, in most cases, of paroxysmal positional nystagmus (PPN) does not cause problems. The nystagmus typical of posterior semicircular canal (PSC) involvement due to canalolithiasis is vertical upwards (upbeating) with a torsional component towards the ear that is downward, so it can be considered as geotropic, also having the typical latency and with a duration of less than 1 minute [2-4]

Some patients who consult for positional vertigo, find a vertically down beating paroxysmal nystagmus with or without a clear torsional component, suggestive of BPPV due to anterior semicircular canal involvement (ASC), but which do not resolve with the maneuvers

Citation: Sergio Carmona., et al. "Downbeating Nystagmus in Benign Paroxysmal Positional Vertigo: an Apogeotropic Variant of Posterior Semicircular Canal". *Current Opinions in Neurological Science* 1.6 (2017): 301-305.

302

destined for that canal or that later develop a nystagmus with characteristics compatible with PSC BPPV, a behavior already described on another occasion by Vanucchi., et al. [1] We present a series of cases of patients with BPPV of posterior semicircular canal apogeotropic variant, atypical manifestation for this type of disease but that should be considered for the therapeutic and prognostic implications

Materials and Methods

We included 20 patients who consulted between January 2016 and April 2017, presenting symptoms and vestibular signs consistent with BPPV of the anterior canal and that did not resolve with replacement maneuvers for that canal. All the patients were evaluated by neurologists or otorhinolaryngologists with special dedication in neuro-otology. Neuroimaging was performed when it was considered necessary. These patients, subsequently, were diagnosed as having PSC BPPV, taking as a criterion the lack of response to the replacement maneuvers for ASC BPPV and the resolution of symptoms/signs with maneuvers for PSC (Semont and Epley).

Results

55% of the patients were women. The average age was 59.6 years. 17 patients consulted for vertigo/positional dizziness, and 8 patients complained of instability. 20% had a history of PSC BPPV, 2 patients with recurrent BPPV, and one patient with mild cranial trauma. 50% of the patients presented positional downbeat nystagmus without a torsional component. 55% of the patients underwent neuroimaging (MRI), which were normal.

All patients underwent replacement maneuvers for ASC BPPV, without obtaining successful results. 5 patients, in the control, develop signs of PSC BPPV. All the patients resolved their symptoms with maneuvers for PSC BPPV (Semont and Epley). (See Table 1) (See Video 1)

Video: Video 1 apogeotropic variant right PSC BPPV.wmv

No.	Sex	Age (years)	History	Reason for consultation	Physical examination	Neuroimaging	PSC BPPV maneuvers and results
1	M	55		Positional vertigo	DB positional nystagmus torsional left in right DH	None	Reverse Semont face down left, face up right, conver- sion to right posterior geotropic BPPV, resolve with right Semont
2	М	66		Positional Dizziness and instability	DB positional nystagmus, torsional left in right DH	Normal	Epley for right PSC BPPV with improvement
3	М	74	recurrent BPPV	Positional vertigo	DB positional nystagmus, torsional left in right DH	Normal	Epley for Right PSC BPPV with improvement
4	M	45		Positional vertigo	DB positional nystagmus torsional right in left DH	None	Reverse Semont face down right, face up left, conver- sion to left posterior geo- tropic BPPV, resolve with left Epley
5	М	34	Head minor trauma	Positional vertigo and instability.	DB positional nystagmus torsional right in left DH	None	Epley for left PSC BPPV with improvement
6	F	61		Positional vertigo	DB positional nystagmus, torsional left in right DH	None	Epley for Right PSC BPPV, doesn't resolve, Semont for right PSC BPPV with improvement
7	F	47	Previous PSC BPPV	Positional vertigo	DB positional nystagmus, torsional left in right DH	Normal	Epley for Right PSC BPPV with improvement

Citation: Sergio Carmona., et al. "Downbeating Nystagmus in Benign Paroxysmal Positional Vertigo: an Apogeotropic Variant of Posterior Semicircular Canal". *Current Opinions in Neurological Science* 1.6 (2017): 301-305.

Downbeating Nystagmus in Benign Paroxysmal Positional Vertigo: an Apogeotropic Variant of Posterior Semicircular Canal

303

8	F	53		Positional vertigo and instability	DB positional nystagmus torsional right in left DH	Normal	Epley for left PSC BPPV no improvement, resolve with Semont for left PSC BPPV
9	F	57		Positional vertigo	DB positional nystagmus torsional right in left DH	Normal	Epley for left PSC BPPV with improvement
10	F	81	Recurrent BPPV	Positional vertigo and dizziness	DB positional nystagmus, torsional left in right DH	Normal	Epley plus Semont for Right PSC BPPV with im- provement
11	M	70	RPSC BPPV	Positional vertigo	DB nystagmus with no response to ASC repositioning maneuver	None	Epley for RPSC BPPV with improvement
12	F	57		Dizziness and instability.	DB nystagmus, maximum in DH to the right, with no response to ASC BPPV repositioning maneuver	None	Epley for LPSC BPPV with improvement
13	F	91		Positional dizziness and instability.	DB nystagmus, maximum in DH to the left, with no response to ASC BPPV repositioning maneuver	None	Epley for RPSC BPPV with improvement
14	M	53		Positional vertigo	DB nystagmus with no response to ASC BPPV repositioning maneuver; later on the patient develops positional nystagmus compatible with LPSC BPPV.	Normal	Epley for LPSC BPPV with symtoms resolution
15	M	70		Positional vertigo	DB nystagmus with no response to ASC BPPV repositioning maneuver; later on the patient develops nystagmus compatible with RPSC BPPV.	Normal	Epley for RPSC BPPV with improvement
16	F	57		Positional vertigo	DB nystagmus, maximum in DH to the left, with no response to ASC BPPV repositioning maneuver	Normal	Epley for RPSC with symptoms resolution
17	F	52		Positional vertigo and instability.	DB nystagmus	None	Epley and Semont for RPSC BPPV with symptoms resolution
18	F	43	LPSC BPPV	Positional vertigo and instability.	DB nystagmus	None	Epley for LPSC BPPV with symptoms resolution
19	F	55		Positional vertigo	DB nystagmus, maximum with DH to the right, with no response to ASC BPPV repositioning maneuver; later on the patient develops nystagmus compatible with LPSC BPPV.	Normal	Epley for LPSC with symptoms resolution
20	M	72	RPSC BPPV	Instability	DB nystagmus with no response to ASC BPPV repositioning maneuver; later on the patient develops nystagmus compatible with RPSC BPPV.	Normal	Epley and Semont for RSC BPPV with symtoms improvement

Pat.: patient; BPPV: vértigo posicional paroxístico benigno; ACS: anterior semicircular canal; PCS: posterior semicircular canal; RPSC: right posterior semicircular canal; DB: downbeat; DH: Dix-Hallpike maneouver; LPSC: left posterior semicircular canal.

All the above patients were no responsive to ASC BPPV repositioning maneuvers

Table 1

304

Discussion

Recently the existence of ASC BPPV has been questioned and more specifically by the possible existence of apogeotropic PSC BPPV [4-6]. We have presented a series of patients who support this last point.

The explanation to justify the presence of downbeat nystagmus in BPPV of the posterior canal is that the otoconia would be in the non-ampullary distal arm of the posterior canal, near the common crus [3,4]

The Dix-Hallpike test, when the otoconias are close to the common crus, would cause the otoconia to move towards the dome, inhibiting the posterior channel, thus producing a downward vertical nystagmus with a torsional component of inhibitory type (Figure 1). This type of nystagmus could be triggered by both the Dix Hallpike maneuver (to the right or left), the Head-Hanging position, and even the lateral position. There is usually no latency, but it may have a crescendo-decrescendo course, and the nystagmus is exhausted in the same way as the typical PSC BPPV. Rising to the upright position does not reverse the nystagmus direction, and it does not fatigue on repeated positional testing [3]. This can be explained by arguing that the excitation of the anterior canal on one side produces the same type of nystagmus as the inhibition of the posterior canal on the other side [3-6]

One of the findings that is difficult to justify is the absence in a large proportion of patients of the torsional component, a phenomenon already described by Jacopo Campi., *et al.* [6] A plausible explanation, is that the vector of the torsional component is smaller than the one that comes from the posterior channel [6].

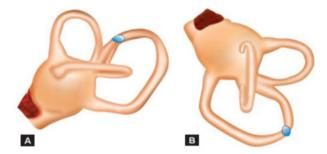

Figure 1A and B: Apogeotropic variant of PSC BPPV, the debris inside the PSC close to the common crus, gravitate toward the PSC ampullary arm.

Conclusion

While it cannot be stated that all BPPV with ASC compromise characteristics are an apogeotropic variant of PSC BPPV, the latter being more frequent than the previous one, it is expected that many positional down beating nystagmus are due to apogeotropic variant of the posterior semicircular canal. This last variant should be kept in mind when the patients did not respond to the typical replacement maneuvers for the ASC BPPV.

Conflict of interest

None.

References

- 1. Kim JS and Zee DS. "Clinical practice. Benign paroxismal positional vertigo". *otolaryngology-Head and Neck Surgery* 370.12 (2014): 1138-1147.
- 2. Von Brevern M., et al. "Benign paroxysmal positional vertigo: Diagnostic criteria". Journal of Vestibular Research 25(2015): 105-117
- 3. Welgampol MS., et al. "Neuro-otology-some recent clinical advances". Journal of Neurology 264.1 (2017): 188-203.

Citation: Sergio Carmona., et al. "Downbeating Nystagmus in Benign Paroxysmal Positional Vertigo: an Apogeotropic Variant of Posterior Semicircular Canal". *Current Opinions in Neurological Science* 1.6 (2017): 301-305.

Downbeating Nystagmus in Benign Paroxysmal Positional Vertigo: an Apogeotropic Variant of Posterior Semicircular Canal

305

- 4. Vannucchi P, et al. "Posterior Semicircular Canal Benign Paroxysmal Positional Vertigo Presenting with Torsional Downbeating Nystagmus: An Apogeotropic Variant". *International Journal of Otolaryngology* (2012):
- 5. Büki B. "Benign Paroxysmal Positional Vertigo Toward New Definitions". Otology and Neurotology 35.2 (2014): 323-328
- 6. Cambi J., *et al.* "Natural course of positional down-beating nystagmus of peripheral origin". *Journal of Neurolology* 260.6 (2013): 1489-1496.

Submit your next manuscript to Scientia Ricerca Open Access and benefit from:

- → Prompt and fair double blinded peer review from experts
- → Fast and efficient online submission
- → Timely updates about your manscript status
- → Sharing Option: Social Networking Enabled
- → Open access: articles available free online
- → Global attainment for your research

Submit your manuscript at:

https://scientiaricerca.com/submit-manuscript.php